

References

- Al-Dajani N, Wootton SH. Cervical lymphadenitis, suppurative parotitis, thyroiditis, and infected cysts. *Infect Dis Clin North Am* 2007; 21:523.
- American Joint Committee on Cancer. Major salivary glands. In: *AJCC Cancer Staging Manual*. 7th ed. New York, Springer; 2010: 79-82.
- Barmeir E, Zina AE, Mahajna A et al. Cerebral CT perfusion in the diagnosis of acute brain infarction. *Harefuah* 2004; 143(12): 881-886.
- Barnes, L.; Appel, BN.; Perez, H.; El-Attar, AM. (Jan 1985). "Myoepithelioma of the head and neck: case report and review.". *J Surg Oncol* 28 (1): 21–8. PMID 2982059.
- Bent JP, Dinges D, Whitehouse A. A pathologic quiz case – Minor salivary gland pleomorphic adenoma of parapharyngeal space *Arch otolaryngology head and neck surg.* 1992
- Bucur A, Dincă O, Niță T, Totan C, Vlădan C (Feb 2011). "Parotid tumors". *Revista de Chirurgie Oro-Maxilo-Facială și Implantologie* 2 (1): 7–10. (in romanian, webpage has a translation button)
- Cate, A.R. *Textbook of Oral Histology: development, structure, and function*. 5th ed. 1998. Page 3. ISBN 0-8151-2952-1.



- Chalian A, Weber RS. Salivary gland tumors. In: Winchester DP, Daly JM, Jones RS, Murphy GP, eds. *Cancer Surgery for the General Surgeon*. Philadelphia, Pa: Lippincott-Raven; 1999:89-98.
- Chapman AHA, Spencer JA, Ashley Guthrie J, and Robinson PJA: The Salivary glands, Pharynx, and Esophagus. In *Textbook of Radiology and Imaging* by David Sutton, Vol.1, Churchill Livingstone, 2003.
- Cheung RL, Russell AC, Freeman J. Does routine preoperative imaging of parotid tumours affect surgical management decision making?. *J Otolaryngol Head Neck Surg*. Jun 2008;37(3):430-4. [Medline.]
- Cho HW, Kim J, Choi J, Choi HS, Kim ES, Kim SH, et al. Sonographically guided fine-needle aspiration biopsy of major salivary gland masses: a review of 245 cases. *AJR Am J Roentgenol*. May 2011;196(5):1160-3. [Medline.]
- Cho HW, Kim J, Choi J, Choi HS, Kim ES, Kim SH, et al. Sonographically guided fine-needle aspiration biopsy of major salivary gland masses: a review of 245 cases. *AJR Am J Roentgenol*. May 2011;196(5):1160-3. [Medline.]
- Computed tomography—Definition from the Merriam-Webster Online Dictionary". Retrieved 2009-08-18.
- Costanzo, L. (2006). *Physiology*, 3rd ed.. Saunders Elsevier. ISBN 10:1-4160-2320-8. intermittent swelling.

- 97

- El Monem MH, Gaafar AH, Magdy EA. Lipomas of the head and neck: presentation variability and diagnostic workup. *J Laryngol Otol* 2006;120:47-55. [PubMed]
- Elluru RG. Physiology of the salivary glands. In: Cummings CW, Flint PW, Haughey BH, et al, eds. *Otolaryngology: Head & Neck Surgery*. 5th ed. Philadelphia, Pa: Mosby Elsevier;2010:chap 84.
- Escudier MP, Brown J E, Drage N A, McGurk M. Extracorporeal shockwave lithotripsy in the management of salivary calculi. *Br J Surg* 2003;90:482-485.
- Faure F. Juvenile recurrent parotitis. *Arch Otolaryngol Head Neck*
- Fehrenbach; Herring "Illustrated Head and Neck Anatomy", Elsevier, 2007, p. 170-17
- Fordice, J. " Adenoid cystic carcinoma of the head and neck - Predictors of morbidity and mortality." *Archives of Otolaryngology - Head and Neck Surgery* 125:2 (February, 1999) pp. 149-152 [1
- Georgia Health Sciences University (February 1 2011). "The future of GHSU begins today". Retrieved 8 February 2011.
- Gilbert J, Li Y, Pinto HA, et al. Phase II trial of taxol in salivary gland malignancies (E1394): a trial of the Eastern Cooperative Oncology Group. *Head Neck*. Mar 2006;28(3):197-204.



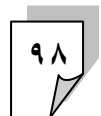

- Gillespie MB, Intaphan J, Nguyen SA. Endoscopic-assisted management of chronic sialadenitis. *Head Neck*. Sep 2011;33(9):1346-51. [Medline.]
- Haggstrom AN, Drolet BA, Baselga E, et al. (September 2006). "Prospective study of infantile hemangiomas: clinical characteristics predicting complications and treatment". *Pediatrics* 118 (3): 882–7. doi:10.1542/peds.2006-0413. PMID 16950977.
- Harboe E, Tjensvoll AB, Vefring HK, Gøransson LG, Kvaløy JT, Omdal R. (2009). Fatigue in primary Sjögren's syndrome—a link to sickness behaviour in animals? *Brain Behav Immun*.23(8):1104–8. doi:10.1016/j.bbi.2009.06.151 PMID 19560535
- Harnsberger HR, Wiggins CH, Hudgins PA, Michel MA, Swartz J, Davidson HC, Macdonald AJ, Glastonbury CM, Cure JK, and Branstetter B: Parotid Space. Section 7 In: *Diagnostic Imaging Head and Neck*, Amirsys, 2005.
- Harrison JD. Modern management and pathophysiology of ranula: literature review. *Head Neck*. Oct 2010;32(10):1310-20. [Medline.]
- Hatchette TF, Mahony JB, Chong S, LeBlanc JJ. Difficulty with mumps diagnosis: what is the contribution of mumps mimickers?. *J Clin Virol*. Dec 2009;46(4):381-3. [Medline.]
- Herman, G. T., *Fundamentals of computerized tomography: Image reconstruction from projection*, 2nd edition, Springer, 2009



- 

Lydiatt W, Quivey J. Salivary gland tumors: Treatment of locoregional disease. up-to-date. May 2009.

Manjunath R, Burman R. Giant submandibular sialolith of remarkable size in the comma area of Wharton's Duct : a case report. J Oral Maxillofac Surg. 2009;67:1329–32.[PubMed]

Mason WH. Mumps. In: Kliegman RM, Behrman RE, Jenson HB, Stanton BF. Kliegman: Nelson Textbook of Pediatrics. 18th ed. Philadelphia, Pa: Saunders Elsevier; 2007: chap 245.

Mason WH. Mumps. In: Kliegman RM, Behrman RE, Jenson HB, Stanton BF. Kliegman: Nelson Textbook of Pediatrics. 18th ed. Philadelphia, Pa: Saunders Elsevier; 2007: chap 245.

Melnick M., Sedghizadeh P. S., Allen C. M., Jaskoll T.". Experimental and Molecular Pathology. 10 November 2011. doi:doi:10.1016/j.yexmp.2011.10.011.

National Comprehensive Cancer Network Clinical Practice Guidelines in Oncology: Head and Neck Cancers. National Comprehensive Cancer Network: 2009. Version 1.2009.

National Comprehensive Cancer Network. NCCN Clinical Practice Guidelines in Oncology: Head and Neck Cancers. v.1.2011. Accessed at www.nccn.org on March 16, 2011.

National Comprehensive Cancer Network. NCCN Clinical Practice Guidelines in



Rogers J, McCaffrey TV. Inflammatory disorders of the salivary glands. In: Cummings CW, Flint PW, Haughey BH, et al, eds. Otolaryngology: Head & Neck Surgery . 5th ed. Philadelphia, Pa: Mosby Elsevier; 2010:chap 86.



Salivary gland cancer. American Cancer Society. http://www.cancer.org/docroot/CRI/content/CRI_2_4_7x_CRC_Salivary_Gland_Cancer_PDF.asp. Accessed Jan. 20, 2010.

Salivary gland cancer. Cancer.Net. <http://www.cancer.net/patient/Cancer+Types/Salivary+Gland+Cancer>. Accessed Jan. 29, 2010.

Shah GV: MR imaging of salivary glands. *Neuroimaging Clin N Am*; 14: 777-808, 2004.

Sinha UK, Ng M. Surgery of the Salivary Glands. *Otolaryngol Clin of North Am*. 1999; 32, No. 5: 887-918.

Song HU, Kwon KJ, and Koh KJ: Adenocarcinoma of the parotid gland with calcification. *Dentomaxillofacial Radiology*; 32: 134-136, 2003.

Stow N, Veivers D, Poole A. Fine-needle aspiration cytology in the management of salivary gland tumors: an Australian experience. *Ear Nose Throat J*. Feb 2004;83(2):128-31. [Medline.]

Suh S, Seol HY, Kim TK, et al. Acinic cell carcinoma of the head and neck: radiology-pathologic correlation. *J Comput Assist Tomogr*. 2005;29: 121-6.

Surg 2008;134:715-9

THEONY HC. imaging of salivary gland tumors. *cancerimaging* 2007



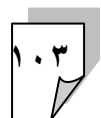

Townsend CM, Beauchamp RD, Evers BM, Mattox KL, eds. Salivary gland tumors. In: Sabiston Textbook of Surgery: The Biological Basis of Modern Surgical Practice. 16th ed. Philadelphia, Pa: WB Saunders; 2001:547-52.

Tumors of the Salivary Glands" (PDF). International Agency for Research on Cancer. Retrieved 2009-07-30.

Unal A, Emre U, Atasoy HT, Sumer MM, Mahmutyazicioglu K. Encephalomyelitis following mumps. Spinal Cord 2005; 8:215-17

Van der Molen AJ and Prokop M: Neck. Ch. 8 In: Spiral and Multislice Computed Tomography of the Body by Prokop M, Galanski M, Van der Molen AJ, and Schaefer-Prokop CM, Thieme: 223-278, 2003.

While, B.; Whiteside, OJ.; Desai, V.; Gurr, P. (Aug 2010). "Sebaceous lymphadenoma: a case report and review of the literature.". Ear Nose Throat J 89 (8): E22-3. PMID 20737364.

Yerli H, Teksam M, Aydin E, Coskun M, Ozdemir H, Agildere AM. Basal cell adenoma of the parotid gland: dynamic CT and MRI findings. Br J Radiol. 2005;78:642-5.[PubMed]

YerliH,TeksamM,AydinE,CoskunM,OzdemirH,AgildereH,AgildereAM.Basa cell adenoma of the parotid gland:dynamiccct and mri findings.Br J Radiol2005

Yoskovitch A. Submandibular sialadenitis/sialadenosis.emedicine Jul 23, 2008.

